

# Mpox皮膚病灶參考圖片



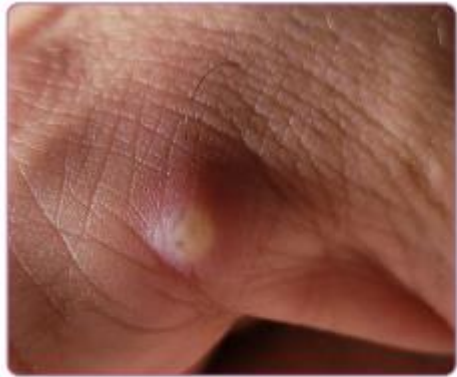

Fig. 16.  
Source: Hospital Clinic de Barcelona (Spain)



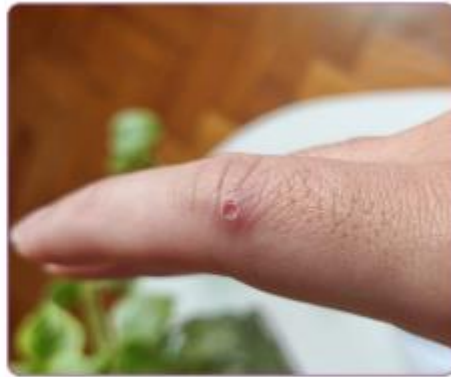

Fig. 17.  
Source: Evandro Chagas National Institute of Infectious Diseases-Fiocruz (Brazil)



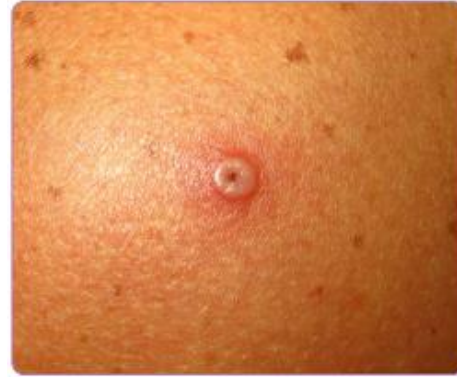

Fig. 22.  
Source: Hospital Clinic de Barcelona (Spain)



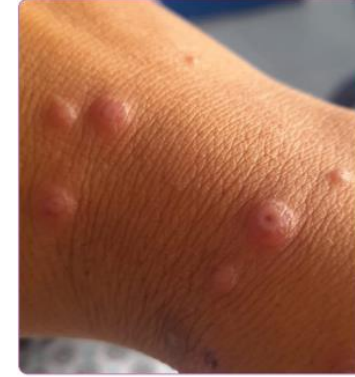

Fig. 4. Pseudopustules on arm mimicking target lesions  
Source: Evandro Chagas National Institute of Infectious Diseases-Fiocruz (Brazil)



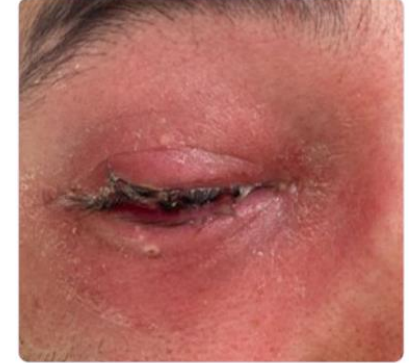

Fig. 37  
Source: Bichat Claude Bernard Hospital, APHP (France)



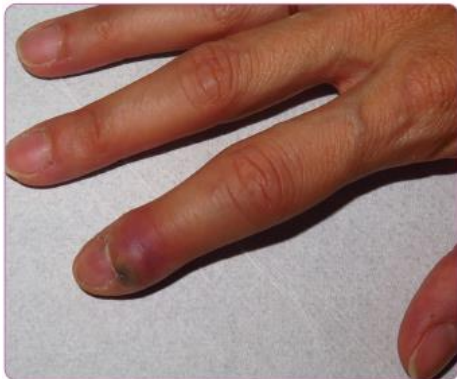

Fig. 18.  
Source: Hospital Clinic de Barcelona (Spain)



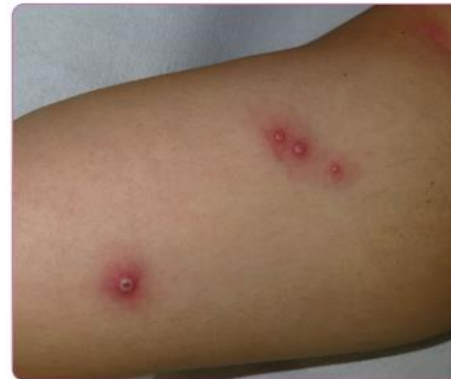

Fig. 19.  
Source: Hospital Clinic de Barcelona (Spain)



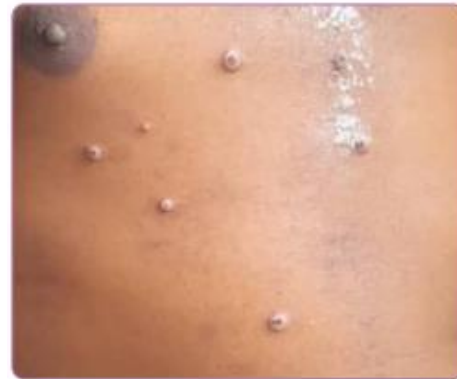

Fig. 24.  
Source: Lagos State University Teaching Hospital (Nigeria)



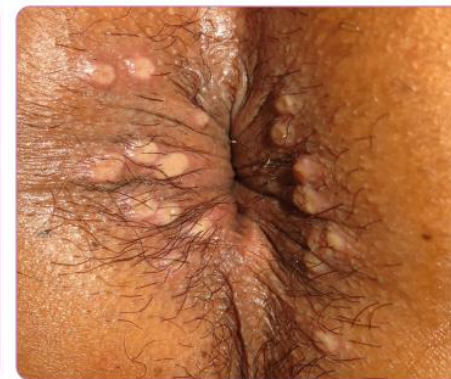

Fig. 12.  
Source: Hospital Clínic de Barcelona (Spain)



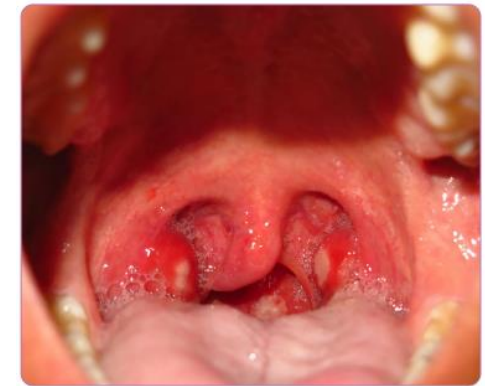

Fig. 13.  
Source: Hospital Clínic de Barcelona (Spain)